KYATHAM CHENDRAMOHAN 22/07/2022 10:47:56

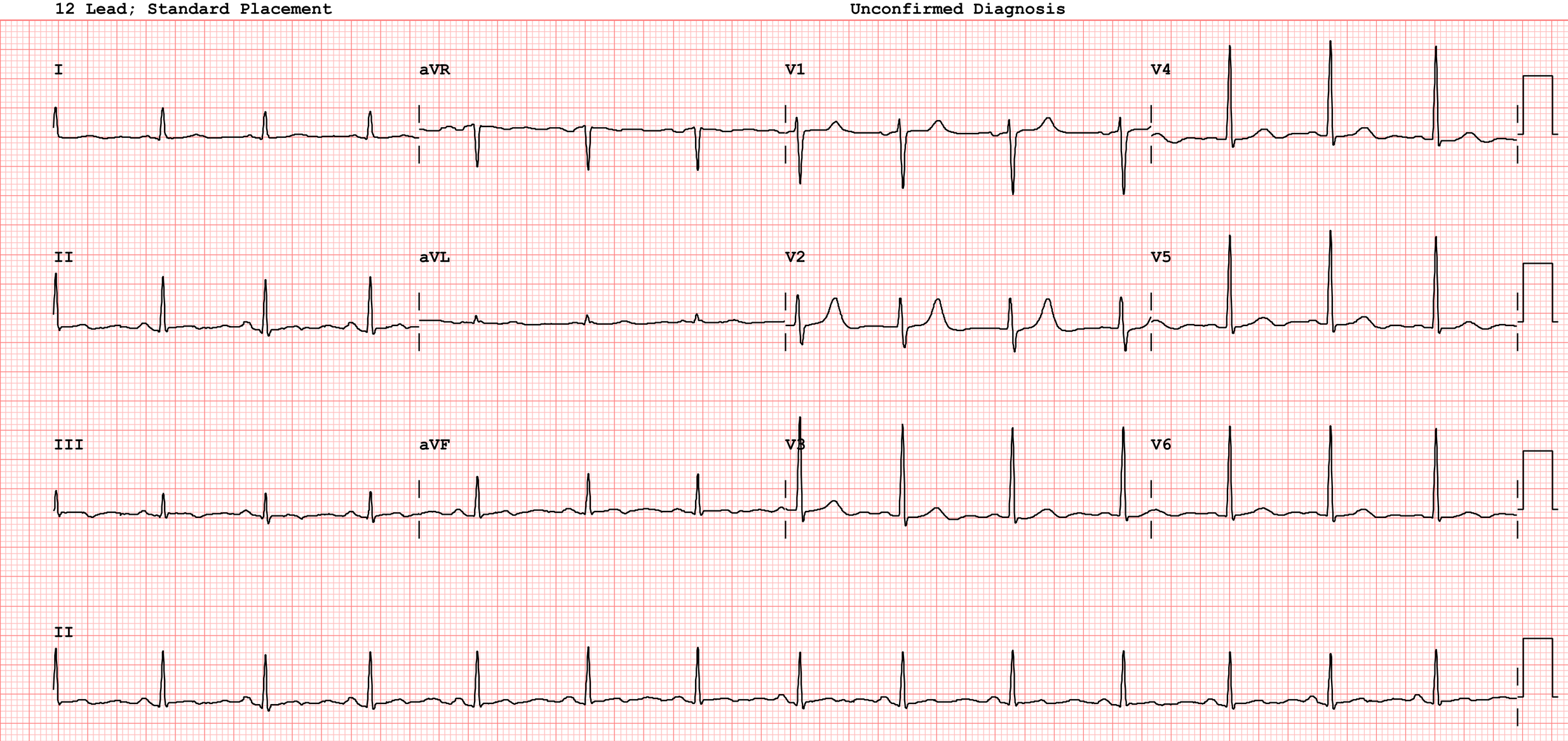
37 Years Male SRINIVASA HEART CENTRE,HNK,WGL.

Rate	83	. SINUS RHYTHM	normal P axis, V-rate 50- 99
RR	723	. ABNORMAL R-WAVE PROGRESSION, EARLY TRANSITION	QRS area>0 in V2
PR	148		
QRSD	80		
QT	387		
QTcB	455		
QTcF	431		
--AXIS--			
P	62		
QRS	46		
T	17		

- OTHERWISE NORMAL ECG -

12 Lead; Standard Placement

Unconfirmed Diagnosis



Device: Speed: 25 mm/sec Limb: 10 mm/mV Chest: 10.0 mm/mV F 60~ 0.15-150 Hz 100B CL P?